



PATIENT INFORMATION SHEET

Gingival Enlargement

Gingival (Gum) enlargement, also known as gingival hyperplasia or hypertrophy, is defined as an abnormal overgrowth of gingival tissues. There are several causes of gingival enlargement and they can be grouped into four categories: 1) inflammatory gingival enlargement, 2) medication-induced gingival enlargement, 3) hereditary gingival fibromatosis, and 4) systemic causes of gingival enlargement.

Inflammatory Gingival Enlargement

The gingival enlargement observed may be localized or generalized and is an inflammatory response that usually occurs when plaque accumulates on the teeth. In most cases, the patient is not accomplishing effective oral hygiene. An example is noted to the right. Gums affected by this condition are often tender, soft, red, and bleed easily. Fortunately, this condition usually resolves with effective oral hygiene practices to remove the offending plaque and irritants on the teeth.



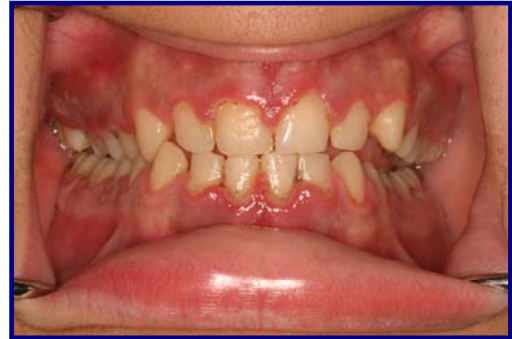

Medication-Induced Gingival Enlargement

Patients who take certain medications may develop gingival enlargement. In contrast to inflammatory gingival enlargement, the gum tissues in this case are typically firm, non-tender, pale pink in color, and do not bleed easily. To the right is an example caused by the cardiovascular drug nifedipine. In severe cases, the gingiva may completely cover the crowns of the teeth causing periodontal disease as well as problems with tooth eruption and alignment. Medication-induced gingival enlargement may resolve either partially or completely when the medication is discontinued. If the medication cannot be discontinued, surgical removal of the excess gingiva (gingivectomy) may be performed but the condition will likely recur. As this condition is somewhat dependent on level of plaque accumulation on the teeth, effective oral hygiene measures may reduce the severity.





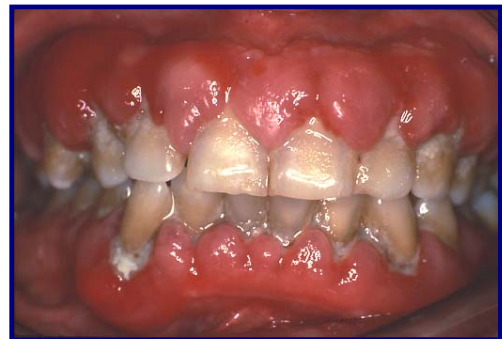

PATIENT INFORMATION SHEET

Gingival Enlargement

Hereditary Gingival Fibromatosis

This is a rare hereditary condition that usually develops during childhood, although some cases may not become evident until adulthood. The condition presents as a slow-growing generalized or occasionally localized non-tender, firm, pale pink enlargement of the gingival. The example to the right reveals how the teeth may become covered by the exuberant gingival overgrowth. Surgical removal of excess gingival is often necessary to avoid impaction and displacement of teeth. Repeated surgical removals may be required because of the recurrent nature of this condition.



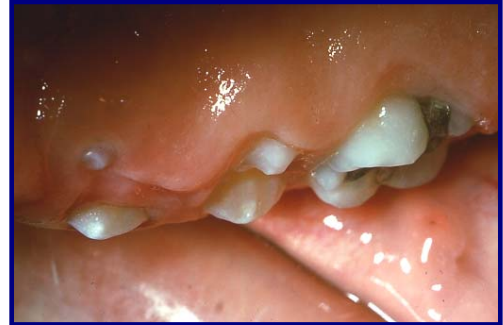

Systemic Causes of Gingival Enlargement

There are numerous systemic conditions that may promote gingival enlargement such as pregnancy, hormonal imbalances, and leukemia. To the right is an example of gingival enlargement associated with pregnancy, also known as a pregnancy tumor or pyogenic granuloma. Gingival enlargement associated with systemic conditions usually resolves when the underlying condition is appropriately managed or in the case of pregnancy, delivery of the child. As in the case of medication-induced gingival enlargement, effective oral hygiene measures may reduce the overall risk of developing gingival enlargement.





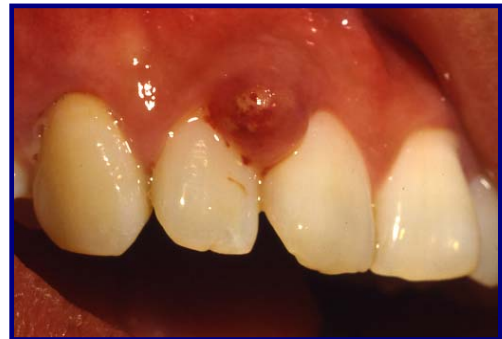

PATIENT INFORMATION SHEET

Gingival Enlargement

QUESTIONS AND ANSWERS ABOUT GINGIVAL ENLARGEMENT

Q: What medications can cause gingival enlargement?

A: The most commonly implicated drugs associated with gingival enlargement are:

1. **Phenytoin:** a commonly prescribed anticonvulsant medication used to treat various types of seizures and convulsions.
2. **Cyclosporine:** an immunosuppressant medication commonly used to prevent organ rejection after transplant. It may also be utilized in the treatment of a variety of other immune-based conditions such as psoriasis, atopic dermatitis, rheumatoid arthritis and nephrotic syndrome.
3. **Calcium channel blockers:** a class of cardiovascular drugs used in the management of conditions such as hypertension, chest pains and irregular heartbeats. Commonly prescribed examples include nifedipine, amlodipine and verapamil.

Q: What are my chances of developing gingival enlargement if I am taking one of the above-mentioned medications?

A: The likelihood of medication-induced gingival enlargement associated with long-term phenytoin use is estimated at 15-50%. For cyclosporine the prevalence is about 27% and for calcium channel blockers the prevalence ranges from 10% to 20%.

Q: Is gingival enlargement associated with the dose of my medication?

A: The dose of the medication appears to be less of an issue than having good oral hygiene (less plaque present on your teeth) at times one begins taking the medication.

Q. What should I do if I notice my gums are enlarged?

A: You should schedule an evaluation by your dentist. Most cases of gingival enlargement are readily explained after the dentist takes a thorough medical history and performs an oral examination. In rare cases, further tests such as lab studies or a biopsy may be necessary to determine the exact cause of your gingival enlargement.



PATIENT INFORMATION SHEET

Gingival Enlargement

Q: Is gingival enlargement contagious?

A: No, these conditions are not infectious. You did not catch it from anyone and cannot pass it on.

Q: What can I do to reduce the severity of gingival enlargement?

A: In general, your ability to practice effective oral hygiene measures on a daily basis helps to reduce your risk of developing gingival enlargement. Your dental team is available to monitor **your** effectiveness and assist you as necessary. For example, you may need to undergo more frequent professional cleanings or may be instructed on improving your brushing technique. Effective oral hygiene is especially important for managing gingival enlargement caused by chronic inflammation. For situations of medication-induced gingival enlargement, your physician may be able to substitute another medication to reduce your risk of developing gingival enlargement. If you have hereditary gingival fibromatosis, your risk of developing enlargement appears to be life-long. For gingival enlargement associated with a systemic condition, management of the underlying systemic condition usually results in reduced gingival enlargement risk.

The information contained in this monograph is for educational purposes only. This information is not a substitute for professional medical advice, diagnosis, or treatment. If you have or suspect you may have a health concern, consult your professional health care provider. Reliance on any information provided in this monograph is solely at your own risk.

ABOUT THE AMERICAN ACADEMY OF ORAL MEDICINE (AAOM) - The AAOM is a 501c6, nonprofit organization founded in 1945 as the American Academy of Dental Medicine and took its current name in 1966. The members of the American Academy of Oral Medicine include an internationally recognized group of health care professionals and experts concerned with the oral health care of patients who have complex medical conditions, oral mucosal disorders, and / or chronic orofacial pain. Oral Medicine is the field of dentistry concerned with the oral health care of medically complex patients and with the diagnosis and non-surgical management of medically-related disorders or conditions affecting the oral and maxillofacial region.

The American Academy of Oral Medicine • (425) 778-6162 • www.aaom.com • PO Box 2016 • Edmonds • WA • 98020-9516